GUIDELINES AND STANDARDS

Recommendations for the Assessment of Carotid Arterial Plaque by Ultrasound for the Characterization of Atherosclerosis and Evaluation of Cardiovascular Risk: From the American Society of Echocardiography

Amer M. Johri, MD, FASE, Vijay Nambi, MD, FASE, Tasneem Z. Naqvi, MD, FASE, Steven B. Feinstein, MD, Esther S. H. Kim, MD, MPH, FASE, Margaret M. Park, ACS, RDCS, RVT, FASE, Harald Becher, MD, PhD, and Henrik Sillesen, MD, DMSc, Kingston, Ontario, Canada; Houston, Texas; Phoenix, Arizona; Chicago, Illinois; Nashville, Tennessee; Cleveland, Ohio; Edmonton, Alberta, Canada; and Copenhagen, Denmark

Atherosclerotic plaque detection by carotid ultrasound provides cardiovascular disease risk stratification. The advantages and disadvantages of two-dimensional (2D) and three-dimensional (3D) ultrasound methods for carotid arterial plaque quantification are reviewed. Advanced and emerging methods of carotid arterial plaque activity and composition analysis by ultrasound are considered. Recommendations for the standardization of focused 2D and 3D carotid arterial plaque ultrasound image acquisition and measurement for the purpose of cardiovascular disease stratification are formulated. Potential clinical application towards cardiovascular risk stratification of recommended focused carotid arterial plaque quantification approaches are summarized. (J Am Soc Echocardiogr 2020; \blacksquare : \blacksquare - \blacksquare .)

Keywords: Carotid plaque, Atherosclerosis, Risk stratification

TABLE OF CONTENTS

Background 2
Rationale 2
Scope 2
Definition of Plaque - Protuberant and Diffuse Types 3
Clinically Significant Carotid Arterial Plaque or CIMT
Quantification Methods 4
Two-Dimensional Techniques for Quantifying Plaque 4

Plaque score 4
Plaque height/thickness 6
Association of Plaque Height with Outcomes 6
Plaque Area 6
Three-dimensional Plaque Quantification 7
3D Plaque Volume Acquisition Protocols 7
Single-region protocol 8

From Queen's University, Kingston, Ontario, Canada (A.M.J.); Baylor College of Medicine, Houston, Texas (V.N.); Mayo Clinic, Phoenix, Arizona (T.Z.N.); Rush Medical College, Chicago, Illinois (S.B.F.); Vanderbilt University Medical Center, Nashville, Tennessee (E.S.H.K.); Cleveland Clinic Heart and Vascular Institute, Cleveland, Ohio (M.M.P.); University of Alberta Hospital, Mazankowski Alberta Heart Institute, Edmonton, Alberta, Canada (H.B.); and Rigshospitalet, University of Copenhagen, Copenhagen, Denmark (H.S.).

The following authors reported no actual or potential conflicts of interest in relation to this document: Amer M. Johri, MD, FASE, Esther S.H. Kim, MD, MPH, FASE.

The following authors reported relationships with one or more commercial interests: Harald Becher, MD, PhD has received research grants from Bracco Imaging, Siemens, and Philips, honorarium for lectures at Bracco sponsored workshops, honorarium for textbooks from Springer/Nature and Oxford University Press, and has been a member of the scientific advisory board for Ultromics. Steven B. Feinstein, MD, has been a scientific advisor to DIA Imaging and a stockholder of Sono-Gene (biotech company). Vijay Nambi, MD, FASE, has a provisional patent filed with Baylor and Roche on use of biomarkers in prediction of heart failure, and was an event adjudicator for a study sponsored by Siemens. Tasneem Z. Naqvi, MD, FASE, has served as a consultant to Cordex and St. Jude Medical. Margaret

M. Park, ACS, RDCS, RVT, FSDMS, FASE, has served on the speaker's bureau for Lantheus Medical Imaging and was a previous speaker and instructor for Northwest Imaging Solutions and Bracco. Henrik Sillesen, MD, DMSc has received honoraria from Philips, Amgen, and Novo Nordisk.

Attention ASE Members:

Visit www.ASELearningHub.org to earn free continuing medical education credit through an online activity related to this article. Certificates are available for immediate access upon successful completion of the activity. Nonmembers will need to join the ASE to access this great member benefit!

Reprint requests: American Society of Echocardiography, Meridian Corporate Center, 2530 Meridian Parkway, Suite 450, Durham, NC 27713 (E-mail: ase@asecho.org).

0894-7317/\$36.00

Copyright 2020 by the American Society of Echocardiography. https://doi.org/10.1016/j.echo.2020.04.021 This document is endorsed by the following American Society of Echocardiography International Alliance Partners and friends:

Argentine Federation of Cardiology, Argentine Society of Cardiology, ASEAN Society of Echocardiography, Asian-Pacific Association of Echocardiography, Australasian Sonographers Association, Canadian Society of Echocardiography, Cardiovascular Imaging Society of the Interamerican Society of Cardiology (SISIAC), Chinese Society of Echocardiography, Department of Cardiovascular Imaging of the Brazilian Society of Cardiology, Echocardiography Section of the Cuban Society of Cardiology, Indian Academy of Echocardiography, Indian Association of Cardiovascular Thoracic Anaesthesiologists, Iranian Society of Echocardiography, Italian Association of Cardiothoracic Anaesthesiologists, Japanese Society of Echocardiography, Korean Society of Echocardiography, Mexican Society of Echocardiography and Cardiovascular Imaging (SOME-ic), National Association of Cardiologists of Mexico AC (ANCAM), National Society of Echocardiography of Mexico (SONECOM), Philippine Society of Vascular Medicine, Saudi Arabian Society of Echocardiography, Thai Society of Echocardiography, Venezuelan Society of Cardiology – Echocardiography Section, and Vietnamese Society of Echocardiography.

Full-vessel protocol 8 Plaque Assessment Beyond Quantification- the Concept of Vulnerability Plaque neovascularization, anatomy, and contrast-enhanced ultrasound 10 Gray Scale Median Analysis 11 Multi-Modality Assessment of Plaque Characterization Application of Carotid Arterial Plaque Imaging in Clinical Practice Primary prevention/asymptomatic patients Symptoms suspicious of coronary artery disease, but normal non-invasive 14 tests Summary

BACKGROUND

Atherosclerotic cardiovascular disease (CVD) remains the leading global cause of morbidity and mortality. Ultrasound imaging of the carotid artery has the ability to provide a unique "window" into the identification of a patient's underlying cardiovascular risk. The presence and degree of atherosclerosis, as defined by plaque presence detected in the carotid arterial system, has been used to estimate and classify or reclassify an individual's cardiovascular risk. Beyond overall risk stratification, carotid atherosclerosis is also a known predictor of other CVD events, such as stroke resulting from luminal vessel stenosis and plaque rupture. 3,4

RATIONALE

Several methods have been used to assess risk for CVD using carotid ultrasound, including the following two distinct approaches: measurement of carotid intima-media thickness (CIMT) and assessment of carotid arterial plaque.^{3,5} CIMT measurement identifies areas of increased carotid artery wall thickness⁶, which provide an easily accessible imaging biomarker for the classification of cardiovascular risk for individuals, as well as population cohorts. However, questions about the precision of CIMT measurements remain, and there is now recognition that the assessment of carotid arterial plaque offers an even greater risk stratification benefit than CIMT. This has led to a paradigm shift in the carotid ultrasound parameters used in risk prediction, specifically, the greater benefit seen with plaque assessment compared with CIMT for risk prediction.⁷

It is now recognized that CIMT may represent more than one distinct morphologic process while plaque primarily reflects athero-

sclerosis. CIMT may predominantly reflect the presence of cardiovascular risk factors (such as hypertension), whereas carotid plaque, a sub-intimal process, may be more reflective of atherosclerosis, as it correlates with overall atherosclerotic burden in the coronary vascular bed. The high prevalence of carotid atherosclerosis in subjects with an otherwise low Framingham risk score has potential implications for screening of subclinical atherosclerosis. Thus, quantification of carotid arterial plaque has emerged as an important tool for CVD risk stratification beyond what is offered by CIMT. This document focuses on the methods to quantify carotid arterial plaque, when present, for the purpose of risk stratification.

CIMT can still provide useful information even if no plaque is present. Currently, CIMT assessment is well described in "The ASE Consensus Statement on the Use of Carotid Ultrasound to Identify Subclinical Vascular Disease and Evaluate Cardiovascular Risk".5 The CIMT related recommendations from this consensus continue to be endorsed by this writing panel. Henceforth, recommendations under the following headings from the previous consensus will not be revisited in the current document: 1) Rationale for Carotid Ultrasound to Identify Subclinical Vascular Disease, Instrumentation, Display and Scanning Technique, 3) Reporting of Carotid Ultrasound Study Results, and 4) Training and Certification of Sonographers and Readers.⁵ The current document complements the previous consensus in its provision of a standardized approach to defining and quantifying carotid arterial plaque by ultrasound beyond the technical approach to CIMT measurement. Specifically the previous consensus did not provide a standardized approach to plaque quantification. Since the publication of the previous consensus in 2008, carotid ultrasound technology has advanced tremendously, first from the widespread availability of a dedicated threedimensional vascular ultrasound probe, and now more recently, following the release of a 3D matrix array probe for carotid ultrasound with concomitant analysis software. The current document is the first to provide systematic recommendations for standardization of the quantification of carotid arterial plaque for the purposes of CVD risk stratification.

SCOPE

This consensus statement provides recommendations for the 2- and 3-dimensional quantification of carotid arterial plaque by ultrasound for the basis of CVD risk stratification. Emerging techniques, including the role of ultrasound enhancing agents (UEA) for assessment of intraplaque neovascularization and composition analysis, are also discussed.

Volume ■ Number ■

Abbreviations and Acronyms

2D = two-dimensional

3D = three-dimensional

ASE = American Society of Echocardiography

CCA = common carotid artery

CIMT = carotid intima-media thickness

CT = computed tomography

CVD = cardiovascular disease

FDG = fluorodeoxyglucose

GSM = grayscale median

ICA = internal carotid artery

IPN = intra-plaque neovascularization

MACE = major adverse cardiovascular events

MRI = magnetic resonance imaging

PDA = pixel distribution analysis

PET = positron emission tomography

UEA = ultrasound enhancing agent

VWV = vessel wall volume

DEFINITION OF PLAQUE - PROTUBERANT AND DIFFUSE TYPES

Carotid arterial atherosclerosis is thought to develop beneath the intimal layer in the sub-intima. In contrast, the medial layer is subject to non-atherosclerotic medial hypertrophy commonly induced by aging and hypertension. Since the largest portion of CIMT (~99% in healthy individuals and \sim 80% when diseased) consists of the medial layer, CIMT has not been shown to consistently add to CVD risk prediction. Carotid plaque, on the other hand, represents the atherosclerotic process itself, and starts in the intimal layer and has thus been shown to predict CVD events better than CIMT. 7,10 Despite this difference in carotid arterial phenotypes, which have been used to describe associations with CVD events and risks^{4,11}, it can be difficult to discern medial thickening from diffuse atherosclerotic plaque. Though some atherosclerotic plagues are discrete lesions that can be easily distinguished from the surrounding wall, plaque can also be eccentric and spread over the surface of the wall, appearing indistinct from the media. In such cases it is difficult to determine whether there is simply medial thickening present or eccentric, diffuse plaque. Thus, arbitrary definitions to define the presence of diffuse plaque beyond a certain CIMT threshold have been proposed. 12 Adding to this complexity is the debate as to whether the transition from increased CIMT to plaque formation is a continuous process¹³, or if CIMT and plaque are truly separate phenotypes. 14

A commonly reported threshold value to define diffuse plaque is a CIMT value greater than 1.5 mm or a focal intimal medial thickening of greater than 50% of the surrounding area. 15,16 However, confusion occurs because ultrasound resolution now allows for the visualization of distinct protuberant plaque lesions that could be smaller than this threshold value. Furthermore, even the threshold CIMT value signi-

fying plaque varies among studies. For example, in one study, plaque was defined as a focal thickening of the intima-media greater than 1 mm, protruding into the lumen, that was at least twice as thick as the surrounding normal CIMT, thus providing varying definitions of plaque ranging from 0.5 mm to >1.5 mm. ¹⁷ In comparison, another study defined plaque as CIMT >1.2 mm. ¹⁸ In contrast, the European Mannheim consensus defined plaque as a focal thickening that encroaches into the lumen by 0.5 mm or by 50% of the surrounding intimal-medial thickness or where CIMT is >1.5 mm.¹⁹

Our writing panel selected a CIMT threshold value signifying plaque that is slightly more conservative than the Mannheim consensus 16,19 by recommending ≥ 1.5 mm (vs > 1.5 mm) as the cut-off CIMT threshold value for the presence of diffuse plague. This newly established Plaque Grading Consensus, described in detail below, now allows for the identification and characterization of protuberant plaque lesions smaller than the CIMT threshold value for identifying diffuse plaque. In other words, we recognize that plaque lesions smaller than 1.5 mm can be highly resolved with today's technology. Advances in ultrasound now allow for identification of such small lesions in exquisite detail, allowing for both quantification and even potential analysis of composition. Thus this modern grading system sets a framework for continued outcomes-based research across the spectrum of plaque lesion shapes, sizes, and types.

Recommendation #1: We recommend that carotid arterial plaque visualized by ultrasound (with or without use of an ultrasound enhancing agent [UEA]) be defined in one of the following 2 ways: 1) any focal thickening thought to be atherosclerotic in origin and encroaching into the lumen of any segment of the carotid artery (protuberant-type plaque) or 2) in the case of diffuse vessel wall atherosclerosis, when carotid intima-media thickness (CIMT) measures ≥ 1.5 mm in any segment of the carotid artery (diffuse-type plaque).

Recommendation #2: We recommend the evaluation of both protuberant and diffuse types of carotid arterial plaque for cardiovascular risk stratification and the serial assessment of atherosclerosis.

Recommendation #3: We recommend that first, the carotid arterial wall be visually scanned for the presence of protuberant plaque, and if absent, then carotid intima-media thickness (CIMT) measurement be performed to identify the presence of diffuse plaque (defined as CIMT ≥ 1.5 mm). If performed, CIMT should be measured as described in the ASE Consensus Statement on the Use of Carotid Ultrasound to Identify Subclinical Vascular Disease and Evaluate Cardiovascular Risk.⁵

CLINICALLY SIGNIFICANT CAROTID ARTERIAL PLAQUE OR **CIMT**

It is recognized that in some centers, repeat evaluation of CIMT in the absence of plaque is considered if CIMT is >75th percentile for age, race, and gender. 20 Despite the lack of evidence surrounding the frequency of repeat testing, an interval for repeat testing of 2-5 years has been utilized in population studies, although published evidence suggests that more frequent CIMT measurements could increase the precision of the assessment of CIMT progression.²¹ Methodological limitations of this study notwithstanding, our expert panel recommends against serial CIMT measurements for CVD risk stratification especially when not meeting the threshold for diffuse plaque (≥ 1.5 mm). We recognized that based on limited or anecdotal evidence, there may be value in serial CIMT measurements in the hands of some experts for research, ^{22,23}, monitoring of progression or regression in specific cases ^{24,25}, and as a potential tool to alter patient behavior.²⁶ Additionally, it is possible that over time, an individual patient may have a CIMT value that has increased to \geq 1.5 mm, signifying the development of diffuse atherosclerotic plaque by our definition; however the clinical utility of such long term CIMT monitoring is not yet established.

We have suggested that a CIMT ≥1.5 mm be considered a clinically significant lesion for patients less than 65 years of age. The thickness (also known as height in the long axis view) of a carotid arterial plaque lesion, whether it is protuberant or diffuse, was chosen as the initial measure to define plaque because of its widespread availability and because this variable can be measured in both protuberant or diffuse types of plaque lesions (Figure 1). Additional quantification techniques such as area and volume apply mostly to protuberant-type plaque lesions, and are difficult to define in atherosclerotic lesions that are diffusely layered along the intimal wall. Such lesions may be focal or diffuse wall calcification layered in a concentric or eccentric manner and may represent atherosclerotic or non-atherosclerotic processes. Accordingly, our panel suggests the grading system for both protuberant and diffuse plaque lesions as described in Figure 1.

The grading system does not reflect the degree of vessel occlusion but attempts to standardize the size of an individual plaque lesion for the purpose of comparison across studies. It is important to note that Grade I characterization applies only to small protuberant types of plaque lesions. This is because, though ultrasound can now resolve such small protuberant lesions, if the plaque is non-protuberant (diffuse or eccentric) and less than 1.5 mm in thickness, it is currently not possible to distinguish whether this is entirely due to medial thickening or is intimal. However at a CIMT value of 1.5 mm or greater (Grades II and III), this framework attributes the thickness to be due to diffuse atherosclerotic plaque (mostly intimal rather than medial) and is thus considered a plaque equivalent. The Grades II and III measurements are applied to obviously protuberant plaque in the same manner for simplicity (Figure 1).

Recommendation #4: We recommend against serial carotid intimamedia thickness (CIMT) measurements in an asymptomatic patient. Repeat measurements are not recommended unless the Grade and (CIMT) meets criteria for diffuse-type plaque (Grades II or III, and CIMT \geq 1.5 mm) in which case it is a plaque equivalent.

QUANTIFICATION METHODS

Two-Dimensional Techniques for Quantifying Plaque

Interest in plaque quantification significantly grew when it was discovered that the presence or absence of plaque conferred additional advantage to risk stratification beyond that provided by CIMT alone (ARIC Study).²⁷ It was recognized that if simply the presence or absence of plaque re-stratified patients beyond traditional risk factors, then examining the amount of plaque may further personalize a patient's risk assessment.

An early, highly variable approach, was to quantifying plaque using a visual **plaque score**, which evaluated and reported the total number of plaques or affected segments occurring anywhere in the common carotid artery (CCA), carotid bulb, or internal carotid artery (ICA) in any wall (near, far, lateral). More precise methods include 2-dimensional (2D) quantification techniques such as the **maximal plaque height** or thickness. Another common 2D approach has been the calculation of the **plaque area** where the area of one or multiple plaques is measured, and the total value reported. The advantages, disadvantages, and data with respect to outcomes for these

2D quantitative measures are briefly summarized followed by recommendations for performance.

Plaque score. The plaque score is a semi-quantitative approach where the total number of sites containing plaque along the CCA, carotid bulb, and ICA are visualized and summed. This approach varies greatly among studies - some investigators count plaque lesions in any visualized segment, whereas others count only the lesions seen in easily identified segments such as the distal first centimeter (cm) of the CCA, bulb, and proximal ICA. Two important analyses from the Rotterdam Study, a prospective, population-based cohort that aimed to determine the occurrence of CVD (among other disease) in elderly people, calculated plaque score using a unique process. Both studies (n_1 =4217 and n_2 =6389) measured the presence of carotid plagues at 6 locations in the carotid arteries (two sides each of the CCA, bifurcation, and ICA). The total plaque score ranged from 0 to 6 and was calculated by adding the number of sites at which a plaque was detected, divided by the total number of sites for which an ultrasound image was available, and multiplying by 6 (maximum number of sites). 28,29 In the second study (n=6389), patients with a plaque score of 0, 1, 2, and \geq 3 points were considered to have no, mild, moderate, or severe carotid atherosclerosis, respectively.^{28,2}

For the purposes of risk prediction, and in order to attempt standardization, we recommend that if a plaque score is being calculated, then lesions limited to the distal 1 cm of the CCA, bulb, and proximal 1 cm of the ICA be included in the counting. ²⁹ The need for further effort toward standardization of the plaque score is recognized.

Clinical studies have shown an association between plaque score and incident CVD. In the Three-city study of 5895 individuals (aged 65-85 years) free of CVD, the presence of plaque in one site was associated with a hazard ratio (HR) of 1.5 I95% confidence interval (CI) = 1.0-2.2I while the HR for plaque at ≥ 2 sites was 2.2 (95% CI = 1.6-3.1; pfor trend < 0.001). The addition of plaque information to traditional risk factors also improved the area under the curve (AUC) for CVD prediction from 0.728 to 0.745 (p=0.04) with a net reclassification index (NRI) of 13.7%. Another study showed that in 367 men (mean age 78 ± 4 years) the hazard ratio for mortality over 4 years increased from 2.89 for a plaque score of 1-2 to 4.53 for a plaque score of 7-12. 31

Advantages. An important advantage of the plaque score is its ease of performance and lack of need for advanced quantification software. Additionally, as a distinct plaque lesion is not quantified with this method, but simply visualized and counted, the angle or plane of imaging is less critical. Despite the plaque score being a relatively gross reflection of the extent of plaque development, it has more predictive utility than simply reporting the absence or presence of plaque. *Disadvantages.* The plaque score is a semi-quantitative method that simply counts the number of lesions. This method does not consider additional parameters such as the size of an individual plaque lesion which would then otherwise better reflect the overall extent of atherosclerosis. Additionally, because the number of plaque lesions at distinct sites is counted in this method, the score may not be clear as to whether two distinct plaque lesions are in fact contiguous, thus providing an overestimation. Similarly, there may be a significant degree of protuberant contiguous plaque, but if this is just one large lesion, the plaque score will underestimate the extent of atheroscle-

Plaque height/thickness. Carotid plaque thickness or height may be considered a variation of the maximal CIMT measurement but differs in that it represents the degree to which the plaque protrudes in a radial manner from its origin, along the vessel wall, into the lumen. To conduct this measurement, some investigators suggest

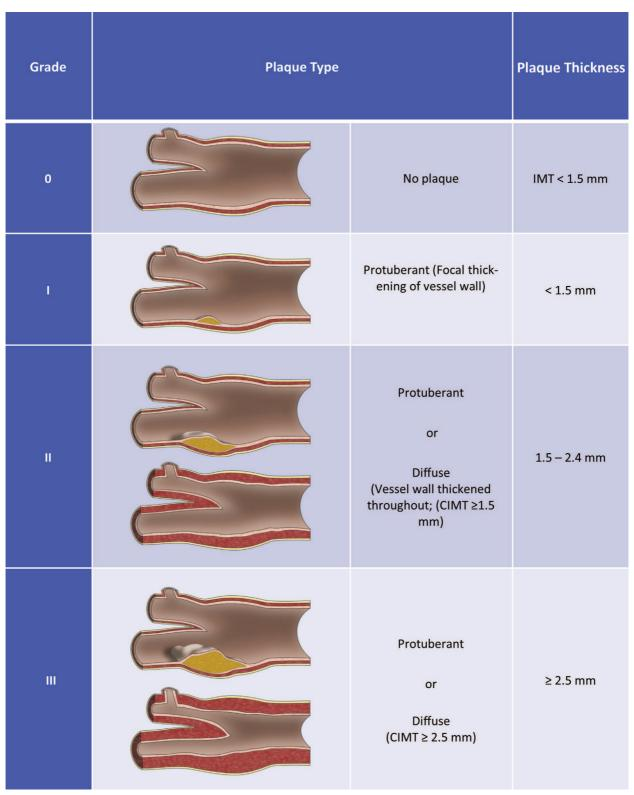

Figure 1 Plaque Grading Consensus: carotid medial thickening and intimal plaque. Carotid intimal-medial thickening is thought to involve thickening of the medial layer whereas plaque is thought to be an intimal process as suggested in this schematic. However, diffuse intimal thickening may also occur that is difficult to distinguish from a medial process, and though not protuberant, eccentric or concentric thickening of 1.5 mm or greater is suggested to be a plaque equivalent by this system.

electrocardiographic gating in order to measure at the same phase of the cardiac cycle. Typically, cross-sectional (transverse) sweeps to evaluate for the presence of plaque are made and then once a plaque lesion is identified, electronic calipers (available with most software) are placed beginning along the origin of the plaque at the vessel wall, into the lumen (at right angles to the wall) along the most protuberant aspect of that particular plaque. The maximum plaque height or thickness among all identified plaque lesions, visualized in both the right and the left carotid arteries, is then reported. It is important to note that studies utilizing this method do not sum the plaque heights measured but report the single largest plaque height measured from any plaque identified in the patient. Plaque height measured in this manner is highly reproducible. The intra-class correlation coefficient for inter-observer and intra-observer reliability were 0.77 and 0.94, respectively, in the Northern Manhattan Study (NOMAS).³² Variability in this method is related to identification of the location within the vessel wall, where plaque height measurement should begin. To reduce variability across studies, we recommend beginning the measurement at the adventitial-medial layer, similar to CIMT measurement.

Association of Plaque Height with Outcomes. Maximum plaque height ≥1.54 mm has been shown to be associated with significant coronary artery disease. Similarly, asymptomatic subjects with advanced atherosclerosis of the carotid artery (carotid plaques with a CIMT ≥ 3.5 mm and flat carotid plaques with a CIMT > 2 mm) have been shown to have a high risk of coronary heart disease. In the High Risk Plaque (HRP) Bioimage study, hazard ratios for major adverse cardiovascular events (MACE) for the maximum carotid plaque thickness were 1.96 (95% CI 0.91-4.25, p = 0.015) for primary MACE [cardiovascular death, myocardial infarction, or strokel and 3.13 (95% CI 1.80-5.51, p < 0.001) for secondary MACE (all-cause death, MI, ischemic stroke, unstable angina, or coronary revascularization).

Advantages. The main advantage of using maximum plaque thickness is that it is a precise quantitative measurement but remains very simple to perform using a standard 2D linear probe. It is usually easy to visualize the largest plaque from any segment of the right and left common carotid arteries, and then one only needs to measure the height of the largest plaque. Furthermore, this method has supportive data demonstrating association with outcomes.³⁶

Disadvantages. Some of the same disadvantages associated with CIMT measurement occur with measurement of plaque thickness as well. It is recognized that common to all two-dimensional ultrasound techniques, the maximal plaque height may be out of plane and underestimated, or overestimated if scanning is not performed through the center of the artery.³⁷ Whether a long- or short-axis view of the artery is obtained, the maximal plaque height will be an underestimate if the acquisition is not through the plane bisecting the largest or most protuberant component of the plaque. Another disadvantage of 2D plaque height is that thickness may not truly reflect the burden of disease, because such lesions also have width. For example, a very small or minor plaque lesion that is protuberant, will have a higher thickness value compared with an extensive and heavily layered plaque that may not be as protuberant but is more eccentric and has a greater overall volume burden. Many of these disadvantages can be overcome through the acquisition of a threedimensional image if technology is available (described in detail below). On balance, the writing group concluded that there are sufficient advantages (especially simplicity) to performing 2D plaque thickness measurement whether this is acquired from a 2D or 3D imaging probe.

Recommendation #5: We recommend that plaque thickness (also known as height) be measured as the initial 2-dimensional approach* for quantification of carotid ultrasound plaque.

*Though plaque height is often measured from 2D images, it can be obtained from a 3D image acquisition when available, to overcome the out-of-plane limitations of 2D imaging.

Recommendation #6: The maximal plaque height should be measured from the side in which a plaque is detected (unilateral) or from both the right and left carotid arterial segments (bilateral) using a caliper placed at the adventitial plane**, and extending into the center of the lumen at right angles to the vessel wall. For the purposes of standardization, this measurement should be taken from any segment of the long and short axis of the carotid artery (bulb, ICA, CCA) and the view and segment reported accordingly.

**This measurement begins at the same plane as where the carotid intima-media thickness (CIMT) measurement begins in order to be consistent with defining plaque beyond the CIMT threshold of >1.5 mm.

Plaque Area. Carotid plaque area is the most advanced of the 2D quantification methods. This method begins with a manual sweep of the carotid artery, typically scanning the artery in cross section, to initially identify plaque lesions. Once identified, the lesion is imaged in a manner that would provide its largest area, usually in the longitudinal view (long axis) of the carotid artery. The lesion is then manually traced using basic software present in most analysis packages. A more advanced analysis can occur if semi-automated or automated software is available. For example, in the High Risk Plaque study protocol, the mediaadventitia boundary and the lumen-intima boundary are marked manually and then the plaque area is traced in an automated manner. If multiple plaques (same artery or bilateral) were present, they would be summed to define the total plaque area. The semi-automated method has been validated with CVD outcomes.38

Advantages. Carotid plaque area provides the most information on plaque "quantity" or burden that is available through 2D ultrasound techniques. For example, compared with plaque height, plaque area would be a better indicator of overall plaque burden in distinguishing an eccentric or large layered plaque from a small, protuberant plaque. There are good data demonstrating the association with incident events and also response to therapy. 39,40 Measurement can be performed with commercially available software.

Disadvantages. Two-dimensional imaging measurements are affected by the imaging plane and can introduce variability into area measurements. Cross-sectional imaging helps mitigate this to an extent. Additionally, judging the extent of plaque, i.e., the area surrounding the maximal plaque thickness can be subjective and hence associated with inherent measurement errors. Other general but important limitations associated with standard 2D imaging of arterial plaque include the operator dependence of this method, variable image quality, out-of-plane registration errors and the time requirement, limiting its use in clinical practice. On balance, the writing group concluded that the disadvantages of measuring plaque area outweigh the current limitations of 2D height measurement, and we have not identified this approach as a recommended technique (See recommendations #5 and #6). Figure 2 provides a summary of current 2D methods, including plaque height and area.

Three-dimensional Plaque Quantification

The emergence of three-dimensional (3D) plaque quantification has overcome many of the disadvantages of 2D techniques. Recent

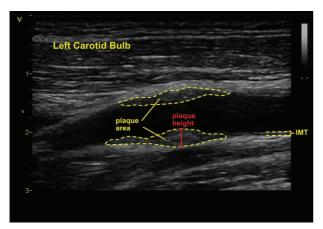

Figure 2 2D methods of plaque assessment. Two-dimensional methods of quantifying arterial plaque, including plaque area and plague height. Intimal-medial thickening is also shown for demonstration but is suggested to be measured in the absence of plaque. As demonstrated in this figure, plaque thickness is measured beginning from the adventitial plane (same plane as where CIMT begins). It is recognized that in some cases the plaque may be mostly intimal, appear distinct from the underlying medial layer, and not extend fully to the medial-adventitial border, however the measurement should still begin from this medial-adventitial plane for the purposes of standardization.

technological developments now permit 3D volumetric characterization of arterial wall anatomy and function, including plaque characterization, with enhanced spatial resolution. 35,42-45

Three-dimensional ultrasound techniques were initially developed using a 2D linear array transducer. Carotid plaque burden was calculated in approximately 6000 U.S. participants without known CVD by summarizing all carotid plaque areas after "sweeping" over the carotid artery from proximal CCA to distal ICA in cross section and adding values from the 2 sides. Carotid plaque burden was shown to predict future major CVD events similarly to coronary calcium score and much better than traditional risk factors. ^{36,46} In another study, carotid plaque volume was calculated by moving a 2D ultrasound transducer manually in cross section and serial scans over time using this method demonstrated that progression in volume (increasing plaque volume) was found to predict future cerebrovascular events and death. 40 Similarly, changes in carotid plaque volume and texture were found to predict future vascular events. ⁴⁷ Using a 2D ultrasound transducer mounted on a motorized rail placed on the neck, carotid plaque volume was calculated reproducibly. 48 Similarly, using a 2D transducer translated into 3D capture by controlling the speed of movement in short axis along the carotid artery has demonstrated that total plaque volume, captured from the distal 1.5 mm of the CCA until 1 cm distal to the bifurcation, predicted future CVD events. 40 Understandably, methods using a mounted probe or registration following a manual sweep introduced operator dependence and/or artifact, affecting variability.

In contrast to the above mounted probes, the first use of a mechanical 3D ultrasound transducer to assess carotid plaque volume was in patients undergoing coronary angiography using a repurposed breastimaging probe. This study found that the prediction of coronary atherosclerosis by the 3D method was superior to 2D ultrasound.³⁷ This study used a 'stacked contour' method to calculate plaque volume. Using the same equipment, carotid plaque volume assessment was shown to be reproducible with an average variability of 5% between measurements, although a considerable number of cases had

to be excluded. ⁴⁹ Subsequent modifications allowed for a mechanical 3D transducer dedicated to vascular imaging. Recently, a 3D matrix array probe for carotid plague assessment has been developed and is now available. Studies using this novel technology are emerging.⁴

The main advantage of 3D quantification is the ability to measure a specific lesion in all planes. This technique provides an opportunity to follow the disease process over time, for example in order to monitor and assess the response to treatment of an individual lesion. The pitfalls of 2D imaging, where the maximal height or area can be missed if out of plane, are now overcome with a full volume assessment of the arterial lesion. Thus the maximal 2D plaque height (as recommended above) can be more accurately obtained if the full shape and extent of the plaque is visualized by 3D. The 'X-plane' function of novel matrix array technology is especially useful for this determination.

Finally, visualization of plaque in 2 planes often demonstrates the complex morphology and shape of plaque, which hitherto has not been well described (Figure 3). Plaque ulceration and surface irregularity are known contributors to plaque vulnerability and are strongly associated with the presence of rupture, plaque hemorrhage, a large lipid core, reduced fibrous tissue, and overall instability. 50 Threedimensional (3D) ultrasound allows for complete visualization of the plaque geometry and surface, allowing for the differentiation between ulceration and gaps between contiguous plaques.⁵¹ 3D ultrasound has been used to detect changes in the progression and regression of ulceration over a mean observation period of 17 months.⁵² The use of 3D ultrasound imaging for the identification and quantification of ulcers in the carotid arteries of patients with carotid stenosis \geq 60% has been noted; the authors found that the presence of 3 or more ulcers correlated with a risk of stroke or death, similar to that predicted by the presence of microemboli.⁵ Further research into the characterization of plaque surface morphology by 3D ultrasound to identify plaque vulnerability and inform cardiovascular risk stratification is required before a recommendation can be made.

The few disadvantages of the 3D technique include the size and weight of the transducer, which is slightly wider than the usual 2D array. Also, performing a 3D acquisition takes from 1-2 seconds for a matrix transducer. Finally, at its current price, the need for specialized quantification software to process a 3D image may be a limitation for its use (Figure 4, Panels A-C). Currently, data for grading of plaque volume is limited, and further study is needed to develop threshold cut-off values that best predict CVD risk. Finally, 3D imaging may add value to CIMT measurement (3D vessel wall volume [VWV] technique), but further study is needed, and our panel does not recommend this approach for clinical practice.

3D Plaque Volume Acquisition Protocols. Three-dimensional plaque volume of the carotid artery may be acquired using 2 different approaches, depending upon the equipment available - either the single-region protocol where only one segment, such as the arterial bulb, is acquired in 3D, or full-vessel protocol where multiple 3D datasets acquired along the length of the vessel are registered. Following acquisition, volume of plaque may be quantified using either the stacked-contour method in multiplanar reconstruction, or with the use of semi-automated software that collates the plaque area of a series of short-axis images from the acquired 3D volume set (Figure 4, Panels A and B). More rapid and user-friendly quantification tools for plaque volume determination are currently under development.

Single-region protocol. In this approach, the 3D dataset is acquired by centering on a single plaque or selected region or vessel landmark, most often the carotid arterial bulb/bifurcation.

Advantages. This protocol facilitates land-marking and identification of an individual lesion that can be serially tracked with repeated

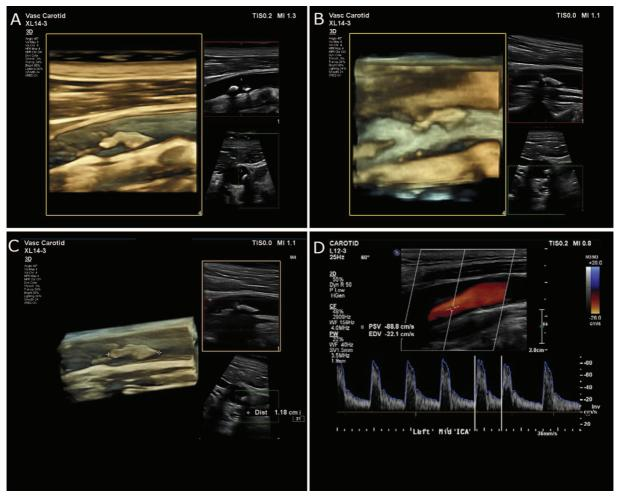

Figure 3 3D plaque acquisition. Three-dimensional imaging of the carotid artery, providing plaque lesion morphology. A-C: Images acquired by a matrix array vascular probe of the left carotid artery. **D**: The protocol was preceded by a two-dimensional image and Doppler velocity assessment that suggested 40% stenosis. The three-dimensional images demonstrated the complexity of the arterial plaque, not appreciated by two-dimensional imaging. Three-dimensional imaging may explain why the velocities were lower than expected, by detailing the complexity of the plaque and identifying additional flow channels through the body of the lesion not visualized by two-dimensional imaging. The degree of protuberance seen by three-dimensional imaging was also not appreciated by two-dimensional imaging alone.

measurements. Additionally, selection of one region for acquisition allows for rapid off-line analysis. For example, it has been shown that plaque found in the arterial bulb alone predicts disease and hence simplifies risk assessment.³⁷ A single-region protocol does not require registration of overlapping regions as would be required with multiple acquisitions from multiple sites along the vessel.

Disadvantages. The main disadvantage of this approach would be missing quantification of plaque that is outside of the region selected for imaging. A second disadvantage may occur related to the equipment available. Using a mechanical transducer, where a 2D linear array is moved along a curved arc, the highest quality of the image occurs around the center of the acquired 3D volume due to the mechanical principle that the angle of the beam formed will not be perpendicular to the vessel further from the center. The use of a matrix transducer eliminates this problem and theoretically provides higher quality imaging with the single-region protocol.

Full-vessel protocol. In this approach, multiple 3D datasets are acquired along all visualized portions of the common and internal carotid arteries.

Advantages. The advantage of this approach is that the volume of all plaque lesions within the carotid artery can be visualized and the total plaque burden can be summed.

Disadvantages. While the time for additional image acquisition is not significantly increased during the scanning procedure, greater expertise, time, and resources are required for off-line analysis and registration of these multiple acquisitions. For example, there is the theoretical risk of quantifying a single plaque lesion twice if it is visualized in 2 contiguous acquisitions due to overlap of the regions scanned. Currently there are no techniques to register multiple contiguous 3D acquisitions in order to avoid overlapping of regions. The other disadvantage is the difficulty in standardizing a protocol across patients due to the anatomic variability in the lengths of the visualized segments of the common and internal carotid arteries. Future work, where plaque burden is indexed to the length the vessel visualized, may help standardize quantification of total plaque burden. The development of automated software may also help to eliminate the problem of registering multiple acquisitions along the entire length of the carotid artery. Outcomes data comparing the

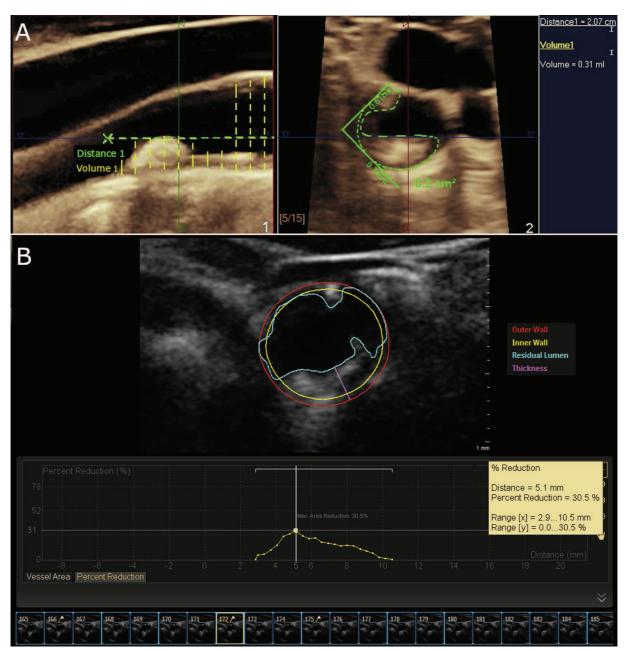

Figure 4 A and B. 3D plague volume analysis. Panel A: Carotid arterial plague, acquired by 3D ultrasound and quantified by the stacked contour method. The arterial plaque is identified in the 3D volume dataset using multi-planar reconstruction (MPR) mode. The length of the plaque is identified, and the stacked contour method allows for area calculation of orthogonal views of the plaque along a series of 'slices.' The slices are integrated by the software to provide a volume measurement. Panel B: Carotid arterial plaque, acquired by 3D ultrasound and quantified using specialized semi-automated software (Philips Healthcare VPQ). The acquisition begins with a short-axis view of the bifurcation in a series of image frames (similar to a video segment). The start (first frame) and end (last frame) of the plaque are outlined in short-axis using an ellipse and represent "no plaque", then the key frame in the center of the plaque is outlined to represent "plaque". The total plaque volume, maximum thickness, and % lumen reduction are automatically calculated. Reference frames can be manually modified as necessary. The software places the outer wall at the medial-adventitial layer (red circle). Following input of the estimated size of the medial thickness (typically 0.5 mm), the software creates the yellow circle representing the intimal-medial thickness 0.5 mm in from the outer wall. Using a form of edge detection, the software traces the residual lumen as echogenic areas extending beyond the inner wall (cyan line). The area between the residual lumen and the inner wall (intimalmedial plane) represents plaque. The software models these parameters for each slice derived from the three-dimensional reconstruction, each of which can be manually reviewed and adjusted. Automated registration of this modeling and slices through the full-volume acquisition provide plaque volume and % lumen reduction.

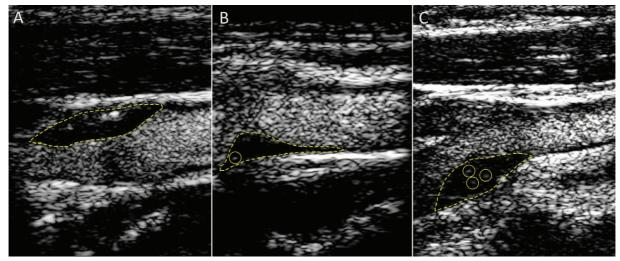

Figure 5 Contrast-enhanced carotid ultrasound for the detection of plaque neovascularization. Adapted from Mantella *et al.*⁶⁰ with permission. Carotid intraplaque neovascularization scoring method. Representative contrast-enhanced ultrasound images of carotid plaques. **(A)** demonstrates a plaque score of 0, no visible microbubbles within the plaque; **(B)** demonstrates a plaque score of 1, minimal microbubbles confined to peri-adventitial area; **(C)** demonstrates a plaque score of 2, microbubbles present throughout the plaque core. The yellow dotted line outlines the plaque lesion. Yellow circles depict intraplaque contrast microbubbles.

full-vessel and single-region 3D protocols have not been reported, and thus our panel acknowledges that the following recommendations are based on expert opinion and consensus.

Recommendation #7: We recommend the quantification of plaque volume for an individual plaque lesion when required (e.g., morphologic assessment, serial assessment, or pre-operative consideration), using either the stacked-contour method or specialized semi-automated tools.

Recommendation #8: We recommend the quantification of right and/or left carotid arterial plaque volume using 3-dimensional ultrasound for cardiovascular risk stratification.

Recommendation #9: We recommend the single-plaque or single-region protocol where the 3-dimensional volume acquisition is centered over the identified plaque or the right and left carotid arterial bulb, allowing for quantification of total plaque volume in the distal common carotid artery (CCA), bulb, and bifurcation, as well as in the portion of the internal carotid artery (ICA) that can be visualized.

Recommendation #10: We recommend the consideration of a full-vessel protocol **provided the following criteria are met:** time, expertise, equipment, and analytic software are available for accurate registration of multiple 3-dimensional volume acquisitions. In this latter protocol, total carotid arterial plaque is calculated by summing the volume of plaque seen in all major segments of the right and left carotid arteries.

Plaque Assessment Beyond Quantification- the Concept of Vulnerability. It is increasingly recognized that major cardiovascular clinical events are not solely a result of linear progression of atherosclerotic vascular narrowing that culminates in an acute luminal obstruction. Rather, acute events are often triggered by pathologic events within an unstable plaque, characterized by increased intraplaque neovascularization driven by local hypoxia, inflammation, etc. 40,49,54,55 This re-assessment of vulnerable plaque physiology has ignited interest in developing an *a priori* biomarker for the identification of plaque features that confer higher risk for subsequent adverse events. In a landmark study in 2010, it was reported that the presence of high intra-plaque vessel density and intra-plaque hemorrhage were the only significant histological findings associated with plaque vulnerability and subsequent clinical cardiovascular events in a

prospective analysis of 818 patients who underwent carotid endarter-ectomy. ⁵⁶ The authors further noted that the presence of macrophage infiltration, a large lipid core, calcification, and smooth muscle cell infiltration within the plaques were not associated with cardiovascular outcomes. These recent observations ⁵⁶ are consistent with an earlier cross-sectional study of patients who had undergone carotid endarterectomy and were found to have increased intraplaque neovascularity compared to patients with no history of CVD events. ⁵⁷ This concept has been further supported by the reported association between increased [¹⁸F]-fluorodeoxyglucose (FDG) uptake in patients with symptomatic carotid stenosis as compared to asymptomatic lesions. ⁵⁸

Plaque neovascularization, anatomy, and contrast**enhanced ultrasound.** The applications of an ultrasound enhancing agent (UEA) in relation to plaque composition are based on its use to enhance overall image quality, resulting in better definition of plaque anatomy, including vessel wall ulcerations. The administration of UEAs in combination with changes required in the technical/power settings are outlined in detail from a past ASE Guidelines Update.⁵⁹ Further, UEAs provide an unparalleled approach to identifying that spatial and temporal heterogeneity of intra-plaque neovascularization (IPN) directly correlated with vulnerable plaque and adverse clinical outcomes (Figure 5). 60 The commercial UEAs used in this application are a solution of gas-filled bubbles that appear hyperechoic on an ultrasound image. ⁶¹ In addition to the assessment of IPN, a simpler use of a UEA is to enhance the luminal border, which can reveal echolucent plaque, and assist in identifying plaque surface irregularities and ulcerations. 41,62,63

At the present time, administration of UEAs, either for IPN assessment or plaque border detection, is off-label and is not mentioned in the most recent ASE guidelines on UEAs.⁶⁴ However, the writing panel recognizes the critical value of UEAs for delineation of echolucent areas of plaque as well as accurate plaque quantification, and their emerging role in detection of plaque vulnerability. Although some outcomes-based research is now published⁶⁰, additional studies are needed to support the inclusion of UEA administration in clinical

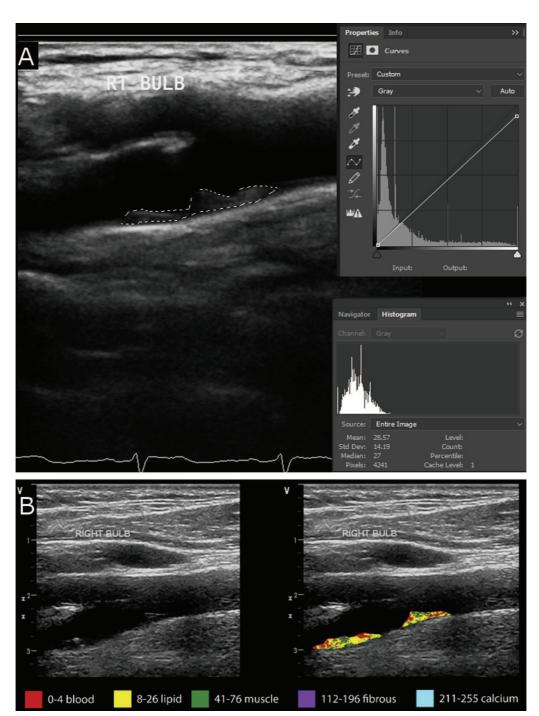

Figure 6 Plaque composition analysis by GSM and pixel distribution analysis (PDA). (A): Grayscale median (GSM) analysis of carotid plaque is conducted by creating a region of interest outlining the plaque, normalizing the plaque so that the lumen is 0 and the adventitia is 190, and obtaining the GSM from the histogram of gray value distribution in the normalized plaque. Adapted from Johri et al.⁶⁹ with permission. (B): Pixel distribution analysis (PDA) showing the color-mapped grayscale ranges representative of different tissue types. Adapted from Herr et al. 70 with permission.

practice recommendations. The writing panel calls for additional research demonstrating the added value of ultrasound enhancing agents (UEAs) for plaque border delineation and for assessment of IPN to identify vulnerability and enhancement of cardiovascular risk stratification.

Gray Scale Median Analysis. Different tissue types have differing levels of echogenicity to produce a range of gray scale values in an ultrasound image. Characterization of these gray scale values may be used to provide information about tissue composition in a region of

interest such as an arterial plaque lesion. 65 While plaque characteristics were initially assessed qualitatively based on appearance and graded according to echogenicity and heterogeneity⁶⁶⁻⁶⁸, the quantitative method of grayscale median (GSM) analysis was developed to extract and quantify the median grayscale value of the plaque from an ultrasound image. The grayscale median is the median gray value of the pixels in the plaque ultrasound image (Figure 6A).

Table 1 Comparison of multi-modality imaging techniques for the assessment of arterial plaque

Modality	Advantages	Disadvantages	Developing Techniques
Ultrasound	 Widely available Non-invasive Portable Low cost Identification of ulceration, intraplaque hemorrhage 2D and 3D quantification 	Operator dependent Technical challenges Acoustic shadowing from calcification Vessel tortuosity	UEAGSM analysis3D lumen assessment
Multidector Computer Tomography (MDCT)	 Image from aortic arch to distal cervical vessels Identification of plaque ulceration, intraplaque hemorrhage Identification and quantification of calcification Quantification of plaque volume 	 Radiation exposure Iodinated contrast exposure Blooming artifact from calcification 	3D lumen geometry for shear stress
Magnetic Resonance Imaging (MR)	 Image from aortic arch to distal cervical vessels High soft tissue contrast High resolution High reproducibility Identification of plaque ulceration, intraplaque hemorrhage 	 Low availability High cost Long procedure time Multiple sequences and protocols Not portable Complex training Safety requirements 	3D based techniquesMolecular MRI
Fluoro-deoxyglucose Positron Emission Tomography (¹⁸ FDG PET)	 Direct imaging of plaque inflammation 	 Lacks anatomic precision Limited spatial resolution Non-specific uptake by surrounding tissues Cost, lack of portability, complex training needs 	 Co-registration with CT and MRI Novel molecular PET tracers

2D, two-dimensional; 3D, three-dimensional; CT, computed tomography; FDG, fluorodeoxyglucose; GSM, grayscale median; MRI, magnetic resonance imaging; PET, positron emission tomography; UEA, ultrasound enhancing agent.

In addition to overall GSM assessment, other attempts have been made to divide the grayscale into ranges to better represent heterogeneity within a plaque; a feature that is lost when the median grayscale value alone is used. To overcome this limitation, the pixel distribution analysis (PDA) method was introduced, which assigned grayscale ranges to various tissues types including blood, lipid, muscle, fibrous tissue, and calcification, demonstrating good correlation to histology. 65

Current GSM approaches quantify echogenicity to determine a threshold value for predicting high risk plaque. The ICAROS (Imaging in Carotid Angioplasty and Risk of Stroke) study was a large-scale investigation into the relationship between carotid plaque echolucency as measured by overall GSM and the risk of stroke during carotid artery stenting.⁷² The ICAROS study demonstrated that the rate of stroke and transient ischemic attack was greater in patients with GSM values ≤25 compared with patients with plaque of GSM >25. Echolucent plaque was more likely to result in embolism in association with angioplasty and stenting, during or following the procedure.⁷² Furthermore, subjects with echolucent atherosclerotic plaques have been shown to be at increased risk of ischemic cerebrovascular events, such as stroke. 73,74 A previous study has reported that plaque with a median GSM of 25.5 was associated with cerebral infarction, and reported the threshold value for risk assessment as a GSM of 35.75 While there has been no consensus on an exact threshold value for classifying plaque as vulnerable, symptomatic plaque is often correlated to GSM values of 30-40.76

A recent study used a method of mapping grayscale value ranges across a plaque using PDA (Figure 6B) in patients assessed for CVD. 70 The authors concluded that increased carotid plaque echogenicity from fibrous and calcium-like tissues correlated with increased coronary artery disease; however, a combination of plaque height, % calcium, and/or % fat increased risk for cardiovascular events. This work points to the potential for incorporating ultrasound carotid plaque composition to enhance risk stratification. Thus, the pattern of gray scale values across a plaque lesion using techniques such as PDA may confer greater risk prediction benefit than a gross GSM value representing the global echogenicity of a plaque. Machine learning techniques analyzing such patterns or plaque texture with risk factors and correlation to outcomes offers attractive avenues of future research to define the relationship between ultrasounddetected gray scale values, additional signals (such as radiofrequency), and the atherosclerotic process. The writing panel calls for further research into the emerging role of gray scale median analysis to identify plaque vulnerability and inform cardiovascular risk stratification.

Multi-Modality Assessment of Plaque Characterization. Plaque characterization has also been investigated using other imaging modalities. Compared to surgical specimens, multidetector computed tomography (CT) has shown a 94% sensitivity and 99% specificity for the detection of ulcerated plaques. When compared to histology, a 100% sensitivity and 64% specificity for the detection of intraplaque hemorrhage has been reported Carotid plaque characteristics assessed by CT have been correlated to acute stroke events. The major

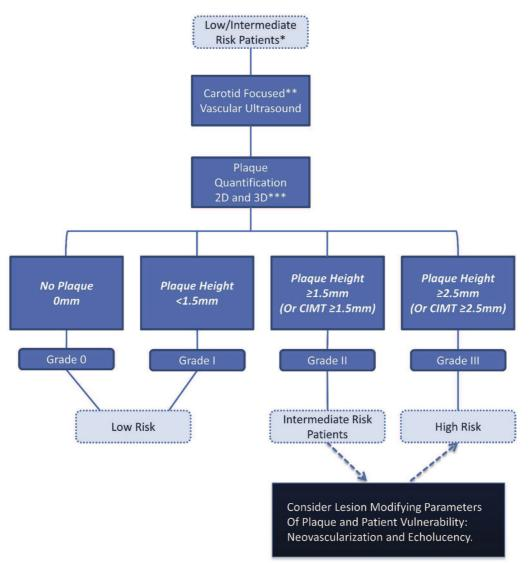

Figure 7 Cardiovascular risk stratification pathway using plaque grading by 2D/3D ultrasound. *Risk Score (Asymptomatic At-Risk Population) adapted from Greenland et al. (2010)⁹⁵: Low Risk: <6% Framingham Risk Score (FRS), Intermediate Risk: Grey Area (6-10% to ≤20% FRS), High Risk: ≥20% FRS. **European Guidelines on CVD Prevention in Clinical Practice (Class Ilb, Level B); adapted from Piepoli *et al.* (2016). 91 ***3D quantification is recommended to determine the maximal plaque height value from either the left or right carotid arterial bulb. 3D volume should also be measured however, a threshold volume has not yet been determined in large outcome studies. The value of 0.08 ml was found to be associated with significant CAD in a selected population. This algorithm requires updating following further 3D plaque volume investigations.

disadvantages of CT for plaque assessment are the radiation exposure and need for iodinated contrast.

Similar to CT, magnetic resonance imaging (MRI) has also demonstrated good correlation with histology for identification of calcification (sensitivity as high as 100%)81, unstable fibrous cap (sensitivity 81%, specificity 90%)⁸², and lipid-rich necrotic core (sensitivity 91.6% and specificity 95%).83 Plaque characterization by MRI has been associated with subsequent neurologic events⁸⁴, but the heterogeneity of imaging protocols and magnet strength used in previous studies, along with high cost and low availability, limit the use of MRI as a routine risk stratification tool.^{84,85}

Enhanced FDG uptake on carotid positron emission tomography (PET) imaging has been shown to correlate with regions of inflammatory cells (macrophages and foam cells) and, to a lesser degree, loose

extracellular matrix and neovascularization in atherosclerotic plaque. 86 Symptomatic unstable carotid plaques demonstrate increased FDG uptake compared to asymptomatic plaques^{87,88}, thus potentially providing a means to identify the vulnerable plaque. Similarly, increased FDG uptake on PET/CT was shown to correlate with decreasing GSM on 2D ultrasound, indicating greater activity in hypoechoic lesions.⁸⁹ The disadvantage of PET for carotid plaque characterization is the limited ability to localize tracer to a precise anatomic structure, but hybrid imaging with CT or MRI have the potential to overcome this limitation. A position paper on PET imaging of atherosclerosis was recently published in an effort to optimize and standardize protocols for imaging and interpretation of PET scans in atherosclerosis. 90 While hybrid PET/CT and PET/MRI hold promise for carotid plaque characterization, further work is required before

these techniques are ready for widespread clinical use. ^{88,90} Table 1 summarizes the advantages and disadvantages of these modalities in comparison to ultrasound. Of note, the non-ultrasound-based methods are valuable for mechanistic research, but given their relative cost, cannot be recommended for serial clinical assessment of atherosclerosis.

APPLICATION OF CAROTID ARTERIAL PLAQUE IMAGING IN CLINICAL PRACTICE

Primary prevention/asymptomatic patients

It appears reasonable to combine established risk scores with plaque imaging. The 2016 European Society of Cardiology Guidelines on Cardiovascular Disease Prevention have included plaque detection as a modifier in cardiovascular risk assessment (class IIb, level B) after the initial assessment has been performed using established risk scores.⁹¹ The same recommendation (class IIb, level B) is given for coronary calcium scoring. A risk modifier is likely to have reclassification potential. 91 Previous work has showed that ultrasound examination allowed improved identification of individuals who could be targeted for prophylactic medical intervention. 92 However, the 2019 American Heart Association/American College of Cardiology guidelines⁹³ and Canadian Guidelines for the Management of Dyslipidemia for the Prevention of in the Adult⁹⁴ have only included coronary calcium scoring but not carotid plaque imaging as a risk modifier. Further studies are needed to obtain more evidence for using plaque assessment as a risk modifier and to define which groups benefit from a combined assessment. This document facilitates this work by recommending standard plaque assessment approaches for comparison across studies. In the assessment of asymptomatic atrisk patients, we suggest a stepwise approach to cardiovascular risk stratification using plaque grading via a focused carotid vascular ultrasound and subsequent 2D or 3D plaque quantification (Figure 7).

Symptoms suspicious of coronary artery disease, but normal non-invasive tests

The functional tests for assessment of coronary artery disease (e.g., stress electrocardiogram, stress echocardiography, stress MRI, and nuclear imaging) cannot detect coronary artery obstruction between 50 and 70%. Although the short-term prognosis of patients with a normal stress test is good, direct assessment of atherosclerosis may be helpful for long-term prognosis and prevention. Recent studies suggest that carotid plaque imaging in patients with normal stress tests provides improved prognostic information: patients without plaque have an excellent prognosis, whereas patients with a normal imaging test for myocardial ischemia, but atherosclerotic plaques in the carotid artery, may benefit from more aggressive medical treatment. 96-100 The combination of carotid plaque assessment with stress testing is a promising area offering enhanced risk stratification. Further multicenter confirmation will allow for consideration of practice recommendations in the future. Monitoring and adjusting treatment of atherosclerosis by repetitive plaque measurements appears to be an attractive application that needs further development of reliable, user friendly tools to assess the carotid plaque burden and clinical studies to define the time intervals and changes in dosing of statins and other medications. The writing panel calls for further development and study of application tools for the integration of carotid plaque assessment into existing risk stratification algorithms and testing.

SUMMARY

This document provides recommendations for the definition and quantification of carotid arterial plaque. A framework for grading atherosclerotic plaque based on thickness is provided to facilitate comparison across studies and monitoring of patient outcomes. Of 2D techniques, plaque height is recommended as the preferred approach and formulated to promote standardization. Three-dimensional volumetric ultrasound quantification is preferred when available, and a recommendation for plaque volume quantification is provided to promote standardization. The role of composition analysis to assess plaque vulnerability and tissue types continues to emerge. The important role of plaque analysis by ultrasound in cardiovascular risk stratification continues to require innovative approaches to dissemination of this knowledge and greater efforts toward translation to practice

NOTICE AND DISCLAIMER: This report is made available by ASE as a courtesy reference source for members. This report contains recommendations only and should not be used as the sole basis to make medical practice decisions or for disciplinary action against any employee. The statements and recommendations contained in this report are primarily based on the opinions of experts, rather than on scientifically-verified data. ASE makes no express or implied warranties regarding the completeness or accuracy of the information in this report, including the warranty of merchantability or fitness for a particular purpose. In no event shall ASE be liable to you, your patients, or any other third parties for any decision made or action taken by you or such other parties in reliance on this information. Nor does your use of this information constitute the offering of medical advice by ASE or create any physician-patient relationship between ASE and your patients or anyone else.

Reviewers: This document was reviewed by members of the 2019–2020 ASE Guidelines and Standards Committee, ASE Board of Directors, ASE Executive Committee, and designated representatives from the European Society for Vascular Surgery and the Society for Vascular Medicine. Reviewers included Azin Alizadehasl, MD, FASE, Gert J. de Borst, MD, PhD, Scott D. Choyce, RDCS, RVT, RDMS, FASE, Craig Fleishman, MD, FASE, Benjamin Freed, MD, FASE, Edward Gill, MD, FASE, Pei-Ni Jone, MD, FASE, Daniella Kadian-Dodov, MD, William E. Katz, MD FASE, Wyman W. Lai, MD, MPH, FASE, Jonathan R. Lindner, MD, FASE, Stephen H. Little, MD, FASE, Carol K. C. Mitchell, PhD, RDMS, RDCS, RVT, RT(R), ACS, FASE, Paul J. Nederkoorn, MD, PhD, David Orsinelli, MD, FASE, Alan S. Pearlman, MD, FASE, Andy Pellett, PhD, RCS, RDCS, FASE, Dermot Phelan, MD, PhD, FASE, Geoffrey A. Rose, MD, FASE, Raymond Stainback, MD, FASE, Cathy West, MSc, DMU, AMS, CHD, FASE, David H. Wiener, MD, FASE, Sithu Win, MD, MPH, and Megan Yamat, RDCS, RCS, FASE.

ACKNOWLEDGEMENTS

In addition to the ASE authors, this document benefited from the expertise of authors and reviewers representing the Society for Vascular Medicine and the European Society for Vascular Surgery. The writing group gratefully acknowledges the assistance of Nicholas Grubic and Julia Herr towards manuscript and figure preparation

REFERENCES

- Lloyd-Jones DM. Cardiovascular risk prediction: basic concepts, current status, and future directions. Circulation 2010;121:1768-77.
- 2. Tardif JC, Heinonen T, Orloff D, Libby P. Vascular biomarkers and surrogates in cardiovascular disease. Circulation 2006;113:2936-42.
- Folsom AR, Kronmal RA, Detrano RC, O'Leary DH, Bild DE, Bluemke DA, et al. Coronary artery calcification compared with carotid intima-media thickness in the prediction of cardiovascular disease incidence: the Multi-Ethnic Study of Atherosclerosis (MESA). Arch Intern Med 2008;168:1333-9.
- Naqvi TZ, Lee M-S. Carotid intima-media thickness and plaque in cardiovascular risk assessment. JACC Cardiovasc Imaging 2014;7:1025-38.
- Stein JH, Korcarz CE, Hurst RT, Lonn E, Kendall CB, Mohler ER, et al. Use of carotid ultrasound to identify subclinical vascular disease and evaluate cardiovascular disease risk: a consensus statement from the American Society of Echocardiography carotid intima-media thickness task force. Endorsed by the Society for Vascular Medicine. J Am Soc Echocardiogr 2008;21:93-111. quiz 189-190.
- Pignoli P, Tremoli E, Poli A, Oreste P, Paoletti R. Intimal plus medial thickness of the arterial wall: a direct measurement with ultrasound imaging. Circulation 1986;74:1399-406.
- Inaba Y, Chen JA, Bergmann SR. Carotid plaque, compared with carotid intima-media thickness, more accurately predicts coronary artery disease events: a meta-analysis. Atherosclerosis 2012;220:128-33.
- Naqvi TZ, Mendoza F, Rafii F, Gransar H, Guerra M, Lepor N, et al. High prevalence of ultrasound detected carotid atherosclerosis in subjects with low Framingham risk score: potential implications for screening for subclinical atherosclerosis. J Am Soc Echocardiogr 2010;23:809-15.
- Spence JD. Technology Insight: ultrasound measurement of carotid plaque—patient management, genetic research, and therapy evaluation. Nat Clin Pract Neurol 2006;2:611-9.
- Nicolaides AN, Beach KW, Efthivoulos K, Pattichis CS. Intima-Media Thickness and Carotid Plaques in Cardiovascular Risk Assessment. Ultrasound and carotid bifurcation atherosclerosis. New York: Springer; 2011.
- Lorenz MW, Markus HS, Bots ML, Rosvall M, Sitzer M. Prediction of clinical cardiovascular events with carotid intima-media thickness. Circulation 2007;115:459-67.
- Ravani A, Werba JP, Frigerio B, Sansaro D, Amato M, Tremoli E, et al. Assessment and relevance of carotid intima-media thickness (C-IMT) in primary and secondary cardiovascular prevention. Curr Pharm Des 2015;21:1164-71.
- 13. Bonithon-Kopp C, Touboul PJ, Berr C, Leroux C, Mainard F, Courbon D, et al. Relation of intima-media thickness to atherosclerotic plaques in carotid arteries. The Vascular Aging (EVA) Study. Arterioscler Thromb Vasc Biol 1996;16:310-6.
- Finn AV, Kolodgie FD, Virmani R. Correlation between carotid intimal/ medial thickness and atherosclerosis: a point of view from pathology. Arterioscler Thromb Vasc Biol 2010:30:177-81.
- Darabian S, Hormuz M, Latif MA, Pahlevan S, Budoff MJ. The role of carotid intimal thickness testing and risk prediction in the development of coronary atherosclerosis. Curr Atheroscler Rep 2013;15:306.
- 16. Touboul PJ, Hennerici MG, Meairs S, Adams H, Amarenco P, Bornstein N, et al. Mannheim carotid intima-media thickness and plaque consensus (2004-2006-2011). An update on behalf of the advisory board of the 3rd, 4th and 5th watching the risk symposia, at the 13th, 15th and 20th European Stroke Conferences, Mannheim, Germany, 2004, Brussels, Belgium, 2006, and Hamburg, Germany, 2011. Cerebrovasc Dis 2012;34:290-6.
- 17. Barnett PA, Spence JD, Manuck SB, Jennings JR. Psychological stress and the progression of carotid artery disease. J Hypertens 1997;15:49-55.
- Handa N, Matsumoto M, Maeda H, Hougaku H, Ogawa S, Fukunaga R, et al. Ultrasonic evaluation of early carotid atherosclerosis. Stroke 1990; 21:1567-72.
- 19. Touboul PJ, Hennerici MG, Meairs S, Adams H, Amarenco P, Bornstein N, et al. Mannheim carotid intima-media thickness consensus

- (2004-2006). An update on behalf of the Advisory Board of the 3rd and 4th Watching the Risk Symposium, 13th and 15th European Stroke Conferences, Mannheim, Germany, 2004, and Brussels, Belgium, 2006. Cerebrovasc Dis 2007;23:75-80.
- 20. Howard G, Sharrett AR, Heiss G, Evans GW, Chambless LE, Riley WA, et al. Carotid artery intimal-medial thickness distribution in general populations as evaluated by B-mode ultrasound. ARIC Investigators. Stroke 1993;24:1297-304.
- Lorenz MW, Polak JF, Kavousi M, Mathiesen EB, Volzke H, Tuomainen TP, et al. Carotid intima-media thickness progression to predict cardiovascular events in the general population (the PROG-IMT collaborative project): a meta-analysis of individual participant data. Lancet 2012;379:2053-62.
- Baldassarre D, Veglia F, Hamsten A, Humphries Steve E, Rauramaa R, de Faire U, et al. Progression of Carotid Intima-Media Thickness as Predictor of Vascular Events. Arterioscler Thromb Vasc Biol 2013;33:2273-9.
- Crouse JR, Raichlen JS, Riley WA, Evans GW, Palmer MK, O'Leary DH, et al. Effect of rosuvastatin on progression of carotid intima-media thickness in low-risk individuals with subclinical atherosclerosis: the METEOR Trial. JAMA 2007;297:1344-53.
- 24. Gacoń J, Przewłocki T, Podolec J, Badacz R, Pieniazek P, Ryniewicz W, et al. The role of serial carotid intima-media thickness assessment as surrogate marker of atherosclerosis control in patients with recent myocardial infarction. Postepy Kardiol Interwencyjnej 2019;15:74-80.
- 25. Gacoń J, Przewłocki T, Podolec J, Badacz R, Pieniazek P, Szymon M, et al. Prospective study on the prognostic value of repeated carotid intima-media thickness assessment in patients with coronary and extra coronary steno-occlusive arterial disease. Pol Arch Intern Med 2019;129:12-21.
- Naslund U, Ng N, Lundgren A, Fharm E, Gronlund C, Johansson H, et al. Visualization of asymptomatic atherosclerotic disease for optimum cardiovascular prevention (VIPVIZA): a pragmatic, open-label, randomised controlled trial. Lancet 2019;393:133-42.
- 27. Nambi V, Chambless L, Folsom AR, He M, Hu Y, Mosley T, et al. Carotid intima-media thickness and presence or absence of plaque improves prediction of coronary heart disease risk: the ARIC (Atherosclerosis Risk In Communities) Study. J Am Coll Cardiol 2010;55:1600-7.
- 28. Hollander M, Bots ML, Del Sol AI, Koudstaal PJ, Witteman JC, Grobbee DE, et al. Carotid plaques increase the risk of stroke and subtypes of cerebral infarction in asymptomatic elderly: the Rotterdam study. Circulation 2002;105:2872-7.
- van der Meer IM, Bots ML, Hofman A, del Sol AI, van der Kuip DA, Witteman JC. Predictive value of noninvasive measures of atherosclerosis for incident myocardial infarction: the Rotterdam Study. Circulation 2004;109:1089-94.
- **30.** Plichart M, Celermajer DS, Zureik M, Helmer C, Jouven X, Ritchie K, et al. Carotid intima-media thickness in plaque-free site, carotid plaques and coronary heart disease risk prediction in older adults. The Three-City Study. Atherosclerosis 2011;219:917-24.
- 31. Stork S, van den Beld AW, von Schacky C, Angermann CE, Lamberts SW, Grobbee DE, et al. Carotid artery plaque burden, stiffness, and mortality risk in elderly men: a prospective, population-based cohort study. Circulation 2004;110:344-8.
- Rundek T, Elkind MS, Pittman J, Boden-Albala B, Martin S, Humphries SE, et al. Carotid intima-media thickness is associated with allelic variants of stromelysin-1, interleukin-6, and hepatic lipase genes: the Northern Manhattan Prospective Cohort Study. Stroke 2002;33: 1420-3.
- 33. Johri AM, Behl P, Hétu M-F, Haqqi M, Ewart P, Day AG, et al. Carotid ultrasound maximum plaque height—a sensitive imaging biomarker for the assessment of significant coronary artery disease. Echocardiography 2016;33:281-9.
- 34. Adams A, Bojara W, Schunk K. Early diagnosis and treatment of coronary heart disease in asymptomatic subjects with advanced vascular atherosclerosis of the carotid artery (type iii and iv b findings using ultrasound) and risk factors. Cardiol Res 2018;9:22-7.

- 35. Sillesen H, Sartori S, Sandholt B, Baber U, Mehran R, Fuster V. Carotid plaque thickness and carotid plaque burden predict future cardiovascular events in asymptomatic adult Americans. Eur Heart J Cardiovasc Imaging 2017;19:1042-50.
- Baber U, Mehran R, Sartori S, Schoos MM, Sillesen H, Muntendam P, et al. Prevalence, impact, and predictive value of detecting subclinical coronary and carotid atherosclerosis in asymptomatic adults: the Bio-Image study. J Am Coll Cardiol 2015;65:1065-74.
- 37. Johri AM, Chitty DW, Matangi M, Malik P, Mousavi P, Day A, et al. Can carotid bulb plaque assessment rule out significant coronary artery disease? a comparison of plaque quantification by two- and three-dimensional ultrasound. J Am Soc Echocardiogr 2013;26:86-95.
- 38. Spence JD. Ultrasound measurement of carotid plaque as a surrogate outcome for coronary artery disease. Am J Cardiol 2002;89:10-5.
- Spence JD, Eliasziw M, DiCicco M, Hackam DG, Galil R, Lohmann T. Carotid plaque area: a tool for targeting and evaluating vascular preventive therapy. Stroke 2002;33:2916-22.
- Wannarong T, Parraga G, Buchanan D, Fenster A, House AA, Hackam DG, et al. Progression of carotid plaque volume predicts cardiovascular events. Stroke 2013;44:1859-65.
- Staub D, Partovi S, Schinkel AF, Coll B, Uthoff H, Aschwanden M, et al. Correlation of carotid artery atherosclerotic lesion echogenicity and severity at standard US with intraplaque neovascularization detected at contrast-enhanced US. Radiology 2010;258:618-26.
- 42. Ainsworth CD, Blake CC, Tamayo A, Beletsky V, Fenster A, Spence JD. 3D ultrasound measurement of change in carotid plaque volume: a tool for rapid evaluation of new therapies. Stroke 2005;36:1904-9.
- **43**. Sandholt BV, Collet-Billon A, Entrekin R, Sillesen HH. Inter-scan reproducibility of carotid plaque volume measurements by 3-D ultrasound. Ultrasound Med Biol 2017;44:670-6.
- 44. Spence JD. Approaching automated 3-dimensional measurement of atherosclerotic plaque volume. J Am Coll Cardiol 2017;70:314-7.
- Spence JD. 3D Ultrasound for imaging and quantifying carotid ulcers. AJNR Am J Neuroradiol 2017;38:E34-6.
- 46. Sillesen H, Muntendam P, Adourian A, Entrekin R, Garcia M, Falk E, et al. Carotid plaque burden as a measure of subclinical atherosclerosis: comparison with other tests for subclinical arterial disease in the High Risk Plaque BioImage study. JACC Cardiovasc Imaging 2012;5:681-9.
- van Engelen A, Wannarong T, Parraga G, Niessen WJ, Fenster A, Spence JD, et al. Three-dimensional carotid ultrasound plaque texture predicts vascular events. Stroke 2014;45:2695-701.
- Landry A, Spence JD, Fenster A. Measurement of carotid plaque volume by 3-dimensional ultrasound. Stroke 2004;35:864-9.
- Kalashyan H, Shuaib A, Gibson PH, Romanchuk H, Saqqur M, Khan K, et al. Single sweep three-dimensional carotid ultrasound: reproducibility in plaque and artery volume measurements. Atherosclerosis 2014;232:397-402.
- Lovett JK, Gallagher PJ, Hands LJ, Walton J, Rothwell PM. Histological correlates of carotid plaque surface morphology on lumen contrast imaging. Circulation 2004;110:2190-7.
- Heliopoulos J, Vadikolias K, Piperidou C, Mitsias P. Detection of carotid artery plaque ulceration using 3-dimensional ultrasound. J Neuroimaging 2011;21:126-31.
- Schminke U, Motsch L, Hilker L, Kessler C. Three-dimensional ultrasound observation of carotid artery plaque ulceration. Stroke 2000;31: 1651-5.
- Madani A, Beletsky V, Tamayo A, Munoz C, Spence JD. High-risk asymptomatic carotid stenosis ulceration on 3D ultrasound vs TCD microemboli. Neurology 2011;77:744-50.
- Krasinski A, Chiu B, Spence JD, Fenster A, Parraga G. Three-dimensional ultrasound quantification of intensive statin treatment of carotid atherosclerosis. Ultrasound Med Biol 2009;35:1763-72.
- Virmani R, Ladich ER, Burke AP, Kolodgie FD. Histopathology of Carotid Atherosclerotic Disease. Neurosurgery 2006;59. S3-219-S3-227.
- Hellings WE, Peeters W, Moll FL, Piers SR, van Setten J, Van der Spek PJ, et al. Composition of carotid atherosclerotic plaque is associated with cardiovascular outcome: a prognostic study. Circulation 2010;121:1941-50.

- 57. Fleiner M, Kummer M, Mirlacher M, Sauter G, Cathomas G, Krapf R, et al. Arterial neovascularization and inflammation in vulnerable patients: early and late signs of symptomatic atherosclerosis. Circulation 2004; 110:2843-50.
- 58. Germano G, Macchioni P, Possemato N, Boiardi L, Nicolini A, Casali M, et al. Contrast-enhanced ultrasound of the carotid artery in patients with large vessel vasculitis: correlation with positron emission tomography findings. Arthritis Care Res (Hoboken) 2017;69:143-9.
- Porter TR, Abdelmoneim S, Belcik JT, McCulloch ML, Mulvagh SL, Olson JJ, et al. Guidelines for the Cardiac Sonographer in the Performance of Contrast Echocardiography: A Focused Update from the American Society of Echocardiography. J Am Soc Echocardiogr 2014; 27:797-810.
- Mantella LE, Colledanchise KN, Hétu M-F, Feinstein SB, Abunassar J, Johri AM. Carotid intraplaque neovascularization predicts coronary artery disease and cardiovascular events. Eur Heart J Cardiovasc Imaging 2019;20:1239-47.
- 61. Staub D, Patel MB, Tibrewala A, Ludden D, Johnson M, Espinosa P, et al. Vasa vasorum and plaque neovascularization on contrast-enhanced carotid ultrasound imaging correlates with cardiovascular disease and past cardiovascular events. Stroke 2010;41:41-7.
- ten Kate GL, van Dijk AC, van den Oord SC, Hussain B, Verhagen HJ, Sijbrands EJ, et al. Usefulness of contrast-enhanced ultrasound for detection of carotid plaque ulceration in patients with symptomatic carotid atherosclerosis. Am J Cardiol 2013;112:292-8.
- 63. van den Oord SC, Akkus Z, Renaud G, Bosch JG, van der Steen AF, Sijbrands EJ, et al. Assessment of carotid atherosclerosis, intraplaque neovascularization, and plaque ulceration using quantitative contrastenhanced ultrasound in asymptomatic patients with diabetes mellitus. Eur Heart J Cardiovasc Imaging 2014;15:1213-8.
- Porter TR, Mulvagh SL, Abdelmoneim SS, Becher H, Belcik JT, Bierig M, et al. Clinical applications of ultrasonic enhancing agents in echocardiography: 2018 American Society of Echocardiography guidelines update. J Am Soc Echocardiogr 2018;31:241-74.
- 65. Lal BK, Hobson RW, Pappas PJ, Kubicka R, Hameed M, Chakhtoura EY, et al. Pixel distribution analysis of B-mode ultrasound scan images predicts histologic features of atherosclerotic carotid plaques. J Vasc Surg 2002;35:1210-7.
- Gray-Weale AC, Graham JC, Burnett JR, Byrne K, Lusby RJ. Carotid artery atheroma: comparison of preoperative B-mode ultrasound appearance with carotid endarterectomy specimen pathology. J Cardiovasc Surg (Torino) 1988;29:676-81.
- Reilly LM, Lusby RJ, Hughes L, Ferrell LD, Stoney RJ, Ehrenfeld WK. Carotid plaque histology using real-time ultrasonography. Clinical and therapeutic implications. Am J Surg 1983;146:188-93.
- **68.** Geroulakos *G*, Ramaswami *G*, Nicolaides A, James K, Labropoulos N, Belcaro G, et al. Characterization of symptomatic and asymptomatic carotid plaques using high-resolution real-time ultrasonography. Br J Surg 1993;80:1274-7.
- Johri AM, Herr JE, Li TY, Yau O, Nambi V. Novel ultrasound methods to investigate carotid artery plaque vulnerability. J Am Soc Echocardiogr 2017;30:139-48.
- Herr JE, Hetu MF, Li TY, Ewart P, Johri AM. Presence of calcium-like tissue composition in carotid plaque is indicative of significant coronary artery disease in high-risk patients. J Am Soc Echocardiogr 2019;32: 633-42.
- El-Barghouty N, Geroulakos G, Nicolaides A, Androulakis A, Bahal V. Computer-assisted carotid plaque characterisation. Eur J Vasc Endovasc Surg 1995;9:389-93.
- 72. Biasi GM, Froio A, Diethrich EB, Deleo G, Galimberti S, Mingazzini P, et al. Carotid plaque echolucency increases the risk of stroke in carotid stenting: the Imaging in Carotid Angioplasty and Risk of Stroke (ICAROS) study. Circulation 2004;110:756-62.
- Mathiesen EB, Bønaa KH, Joakimsen O. Echolucent plaques are associated with high risk of ischemic cerebrovascular events in carotid stenosis. Circulation 2001;103:2171-5.

Journal of the American Society of Echocardiography

Volume ■ Number ■

- 74. Huibers A, de Borst GJ, Bulbulia R, Pan H, Halliday A. Plague echolucency and the risk of ischaemic stroke in patients with asymptomatic carotid stenosis within the first Asymptomatic Carotid Surgery Trial (ACST-1). Eur J Vasc Endovasc Surg 2016;51:616-21.
- 75. Falkowski A, Kaczmarczyk M, Cieszanowski A, Goracy I, Poncyliusz W, Wilk G. Computer-assisted characterisation of a carotid plaque. Med Sci Monit 2004;10(Suppl 3):67-70.
- 76. Kyriacou EC, Pattichis C, Pattichis M, Loizou C, Christodoulou C, Kakkos SK, et al. A review of noninvasive ultrasound image processing methods in the analysis of carotid plaque morphology for the assessment of stroke risk. IEEE Trans Inf Technol Biomed 2010;14: 1027-38
- 77. Saba L, Caddeo G, Sanfilippo R, Montisci R, Mallarini G. Efficacy and sensitivity of axial scans and different reconstruction methods in the study of the ulcerated carotid plaque using multidetector-row CT angiography: comparison with surgical results. AJNR Am J Neuroradiol 2007; 28:716-23.
- 78. Ajduk M, Pavic L, Bulimbasic S, Sarlija M, Pavic P, Patrlj L, et al. Multidetector-row computed tomography in evaluation of atherosclerotic carotid plaques complicated with intraplaque hemorrhage. Ann Vasc Surg 2009:23:186-93.
- 79. Wintermark M, Jawadi SS, Rapp JH, Tihan T, Tong E, Glidden DV, et al. High-resolution CT imaging of carotid artery atherosclerotic plaques. AJNR Am J Neuroradiol 2008;29:875-82.
- 80. Wintermark M, Arora S, Tong E, Vittinghoff E, Lau BC, Chien JD, et al. Carotid plaque computed tomography imaging in stroke and nonstroke patients. Ann Neurol 2008;64:149-57.
- 81. Cappendijk VC, Cleutjens KB, Kessels AG, Heeneman S, Schurink GW, Welten RJ, et al. Assessment of human atherosclerotic carotid plaque components with multisequence MR imaging: initial experience. Radiology 2005;234:487-92.
- 82. Mitsumori LM, Hatsukami TS, Ferguson MS, Kerwin WS, Cai J, Yuan C. In vivo accuracy of multisequence MR imaging for identifying unstable fibrous caps in advanced human carotid plaques. J Magn Reson Imaging 2003:17:410-20.
- 83. Puppini G, Furlan F, Cirota N, Veraldi G, Piubello Q, Montemezzi S, et al. Characterisation of carotid atherosclerotic plaque: comparison between magnetic resonance imaging and histology. Radiol Med 2006;111:
- 84. Gupta A, Baradaran H, Schweitzer AD, Kamel H, Pandya A, Delgado D, et al. Carotid plaque MRI and stroke risk: a systematic review and metaanalysis. Stroke 2013;44:3071-7.
- 85. Huibers A, de Borst GJ, Wan S, Kennedy F, Giannopoulos A, Moll FL, et al. Non-invasive carotid artery imaging to identify the vulnerable plaque: current status and future goals. Eur J Vasc Endovasc Surg 2015;50:
- 86. Liu J, Kerwin WS, Caldwell JH, Ferguson MS, Hippe DS, Alessio AM, et al. High resolution FDG-microPET of carotid atherosclerosis: plaque components underlying enhanced FDG uptake. Int J Cardiovasc Imaging 2016:32:145-52.
- 87. Chowdhury MM, Tarkin JM, Evans NR, Le E, Warburton EA, Hayes PD, et al. (18)F-FDG uptake on PET/CT in symptomatic versus asymptomatic carotid disease: a meta-analysis. Eur J Vasc Endovasc Surg 2018;56:172-9.
- 88. Rudd JH, Warburton EA, Fryer TD, Jones HA, Clark JC, Antoun N, et al. Imaging atherosclerotic plaque inflammation fluorodeoxyglucose positron emission tomography. Circulation 2002; 105:2708-11.

- 89. Graebe M, Pedersen SF, Hojgaard L, Kjaer A, Sillesen H. 18FDG PET and ultrasound echolucency in carotid artery plaques. JACC Cardiovasc Imaging 2010;3:289-95.
- 90. Bucerius J, Hyafil F, Verberne HJ, Slart RH, Lindner O, Sciagra R, et al. Position paper of the Cardiovascular Committee of the European Association of Nuclear Medicine (EANM) on PET imaging of atherosclerosis. Eur J Nucl Med Mol Imaging 2016;43:780-92.
- 91. Piepoli MF, Hoes AW, Agewall S, Albus C, Brotons C, Catapano AL, et al. 2016 European Guidelines on cardiovascular disease prevention in clinical practice: The Sixth Joint Task Force of the European Society of Cardiology and Other Societies on Cardiovascular Disease Prevention in Clinical Practice (constituted by representatives of 10 societies and by invited experts) Developed with the special contribution of the European Association for Cardiovascular Prevention & Rehabilitation (EACPR). Eur Heart J 2016;37:2315-81.
- 92. Bedi R, Nagra A, Fukumoto T, Lynum S, Sengupta P, Aw J, et al. Detection of subclinical atherosclerosis in peripheral arterial beds with B-mode ultrasound: a proposal for guiding the decision for medical intervention and an artifact-corrected volumetric scoring index. Glob Heart 2014;9:367-78.
- 93. Arnett DK, Blumenthal RS, Albert MA, Buroker AB, Goldberger ZD, Hahn EJ, et al. 2019 ACC/AHA guideline on the primary prevention of cardiovascular disease: a report of the American College of Cardiology/American Heart Association task force on clinical practice guidelines. Circulation 2019;140:e596-646.
- 94. Anderson TJ, Gregoire J, Pearson GJ, Barry AR, Couture P, Dawes M, et al. 2016 Canadian Cardiovascular Society guidelines for the management of dyslipidemia for the prevention of cardiovascular disease in the adult. Can J Cardiol 2016;32:1263-82.
- 95. Greenland P, Alpert JS, Beller GA, Benjamin EJ, Budoff MJ, Fayad ZA, et al. 2010 ACCF/AHA Guideline for assessment of cardiovascular risk in asymptomatic adults: a report of the American College of Cardiology Foundation/American Heart Association task force on practice guidelines developed in collaboration with the American Society of Echocardiography, American Society of Nuclear Cardiology, Society of Atherosclerosis Imaging and Prevention, Society for Cardiovascular Angiography and Interventions, Society of Cardiovascular Computed Tomography, and Society for Cardiovascular Magnetic Resonance. J Am Coll Cardiol 2010;56:e50-103.
- 96. Ahmadvazir S, Shah BN, Zacharias K, Senior R. Incremental prognostic value of stress echocardiography with carotid ultrasound for suspected CAD. JACC Cardiovasc Imaging 2018;11:173-80.
- 97. Ahmadvazir S, Zacharias K, Shah BN, Pabla JS, Senior R. Role of simultaneous carotid ultrasound in patients undergoing stress echocardiography for assessment of chest pain with no previous history of coronary artery disease. Am Heart J 2014;168:229-36.
- 98. Vidal-Perez R, Franco-Gutierrez R, Perez-Perez AJ, Franco-Gutierrez V, Gascon-Vazquez A, Lopez-Lopez A, et al. Subclinical carotid atherosclerosis predicts all-cause mortality and cardiovascular events in obese patients with negative exercise echocardiography. World J Cardiol 2019; 11:24-37.
- 99. Johri AM, Calnan CM, Matangi MF, MacHaalany J, Hétu M-F. Focused vascular ultrasound for the assessment of atherosclerosis: a Proof-of-Concept Study. J Am Soc Echocardiogr 2016;29:842-9.
- 100. Anand SS, Bosch J, Eikelboom JW, Connolly SJ, Diaz R, Widimsky P, et al. Rivaroxaban with or without aspirin in patients with stable peripheral or carotid artery disease: an international, randomised, double-blind, placebo-controlled trial. Lancet 2018;391:219-29.